

Xrays of patients with knee osteoarthritis – early/intermediate stage



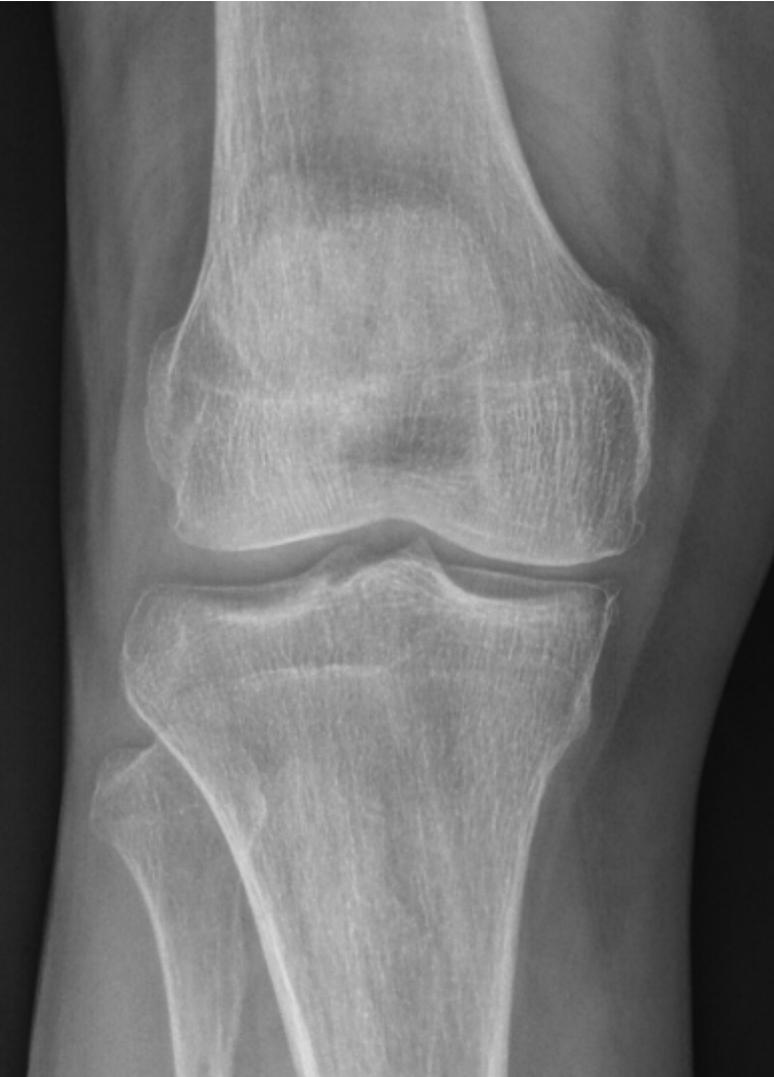

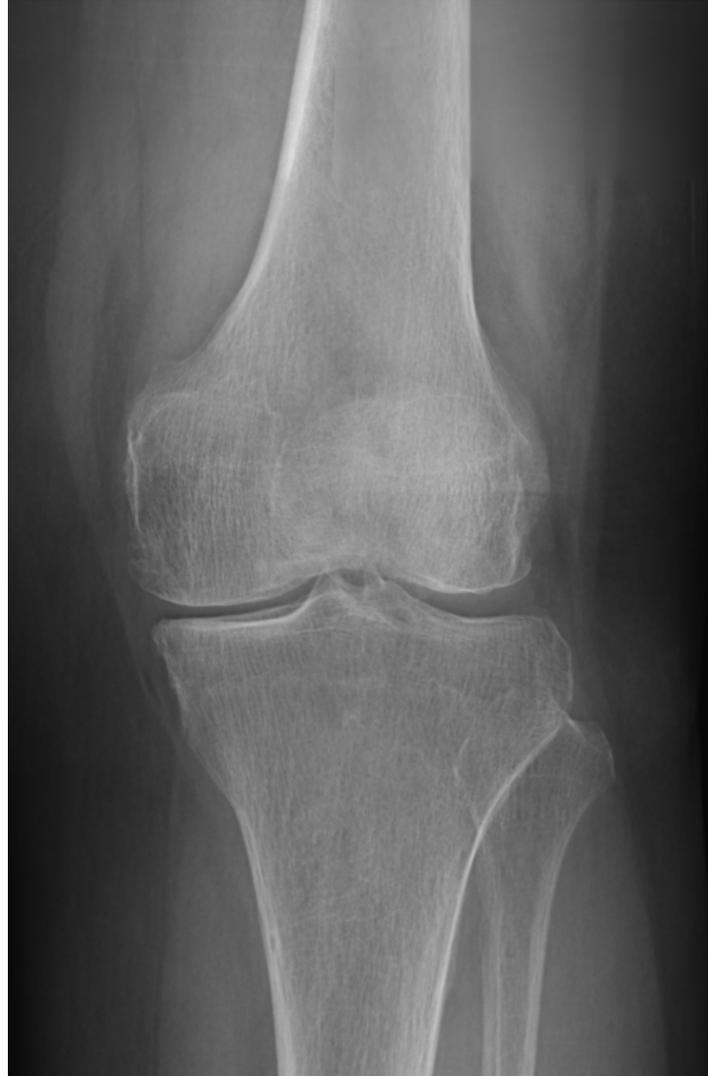

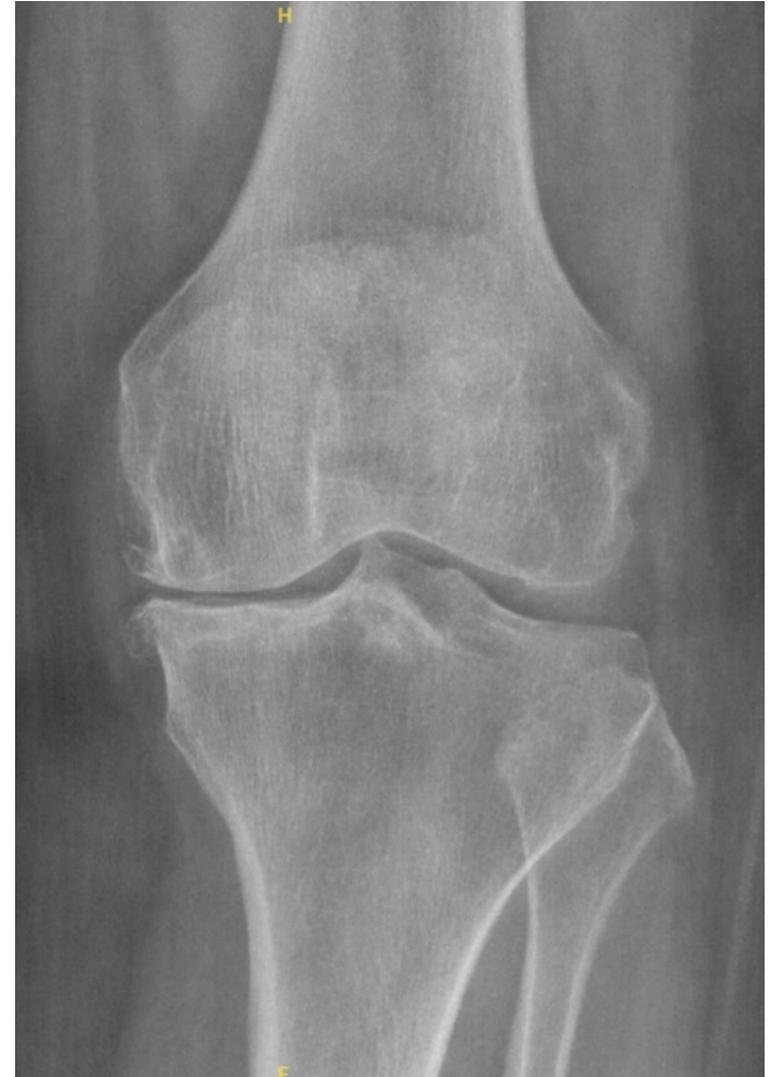

Xrays of patients with knee osteoarthritis – late stage



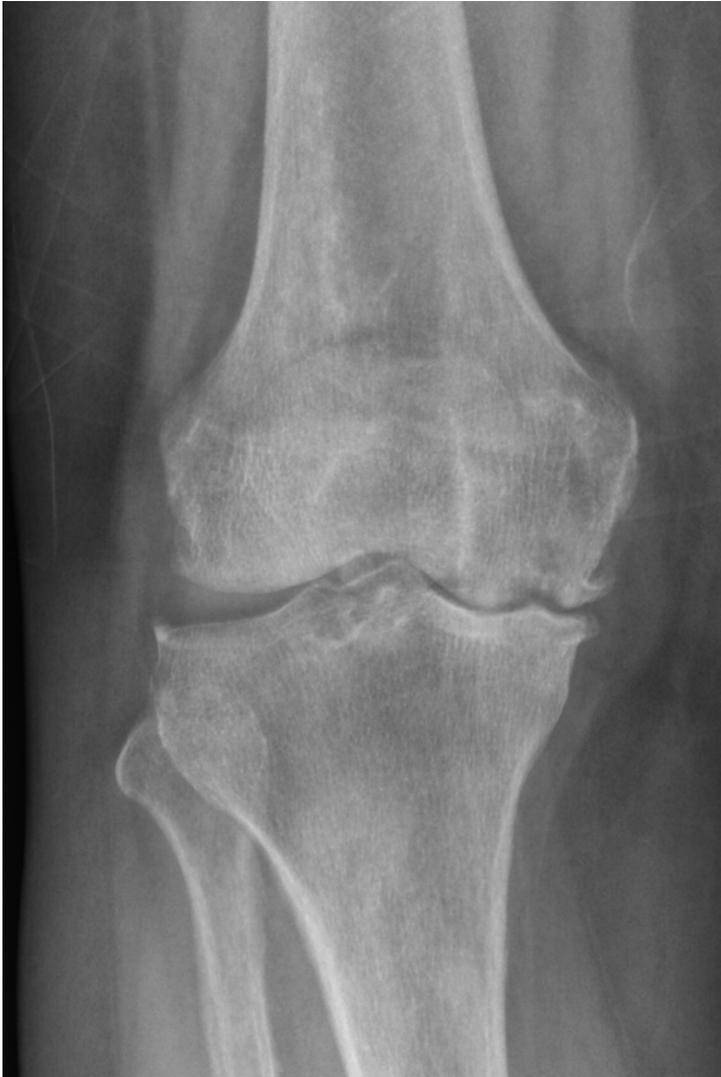

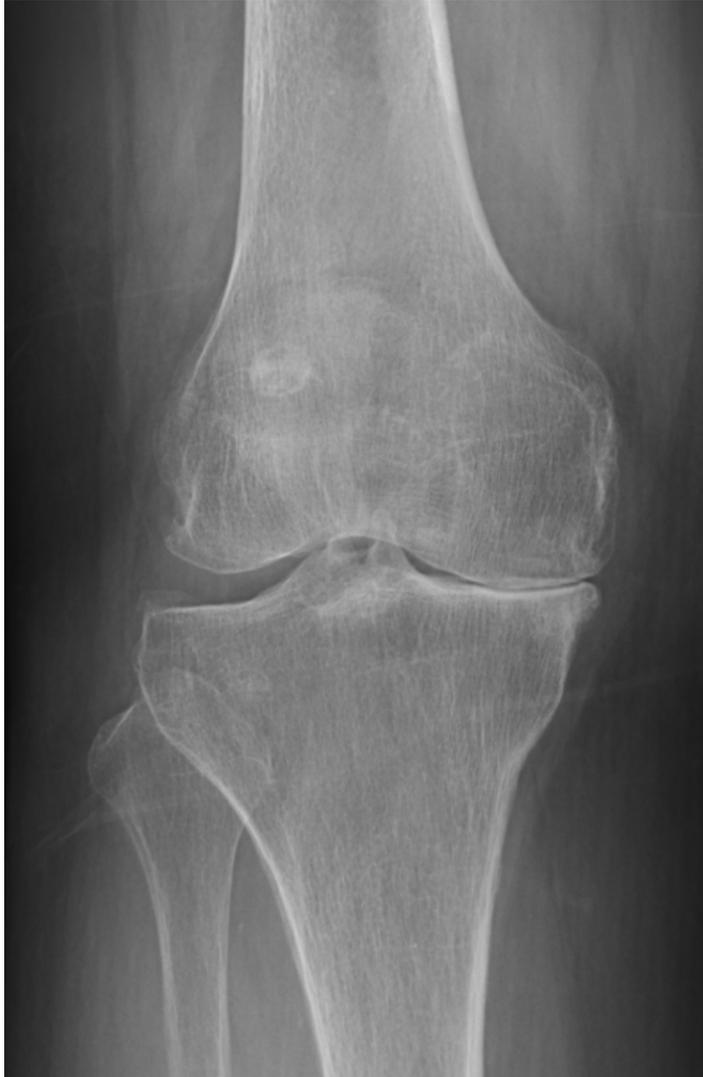

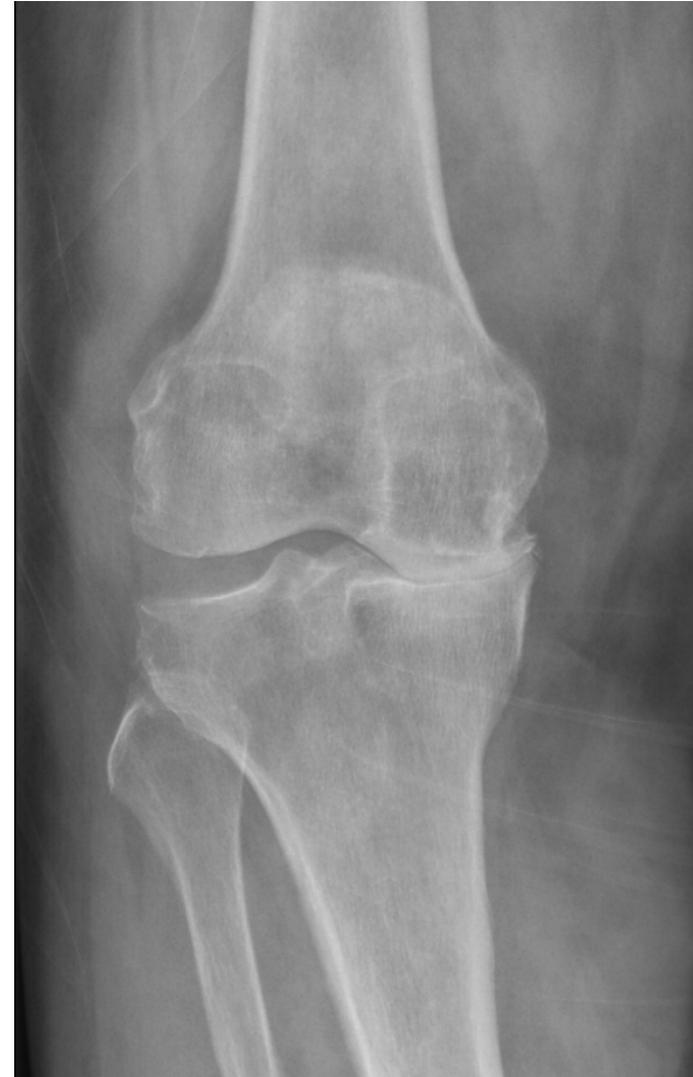

Intraoperative photo

